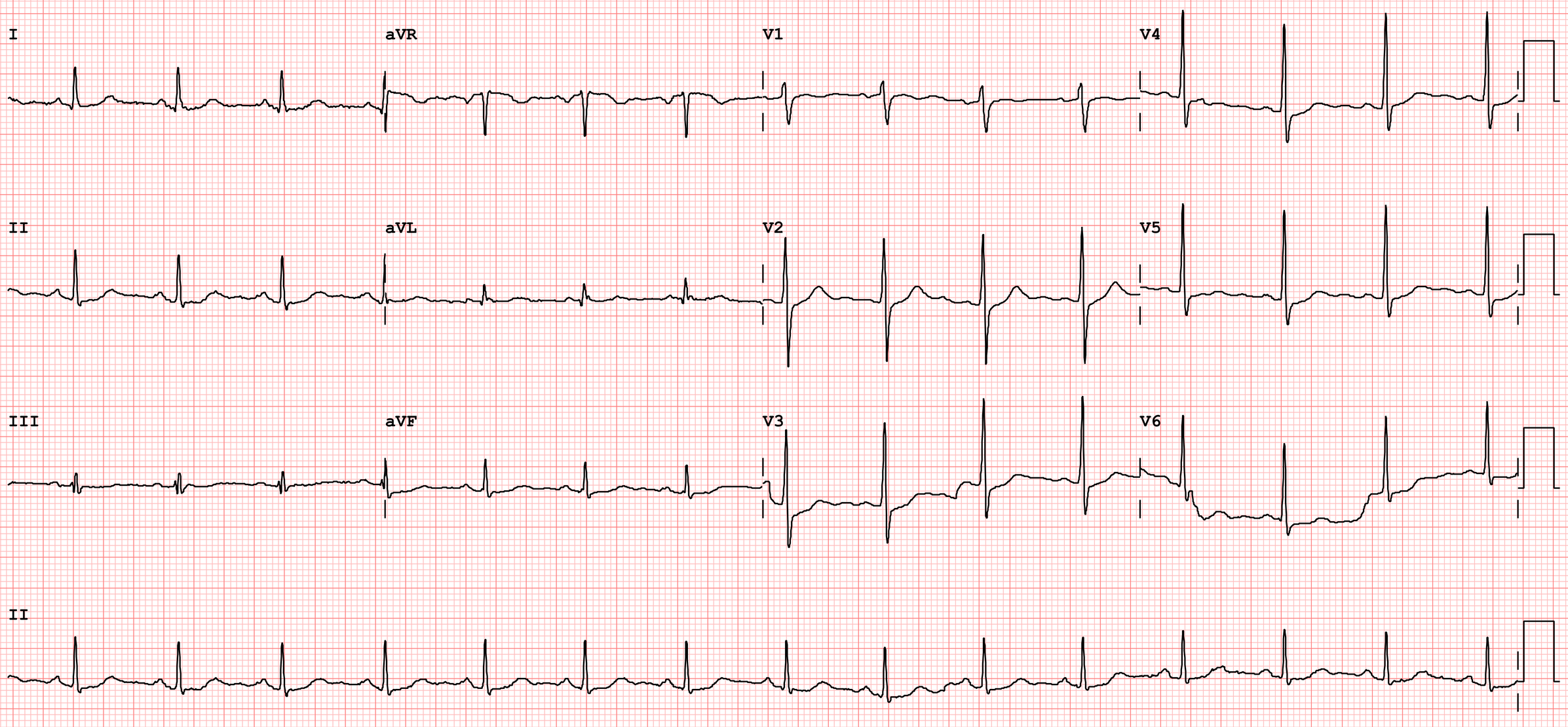
ARUKALA SRINIVAS 28/08/2020 15:44:34

48 Years Male SRINIVASA HEART CENTRE,HNK,WGL.

Rate	90	. SINUS RHYTHM	normal P axis, V-rate 50- 99
RR	667	. ABNORMAL R-WAVE PROGRESSION, EARLY TRANSITION	QRS area>0 in V2
PR	141		
QRSD	87		
QT	346		
QTcB	424		
QTcF	396		
--AXIS--			
P	48		
QRS	38		
T	30		

- OTHERWISE NORMAL ECG -

12 Lead; Standard Placement Unconfirmed Diagnosis



Device: Speed: 25 mm/sec Limb: 10 mm/mV Chest: 10.0 mm/mV F 60~ 0.15-150 Hz 100B CL P?